

- Venous Leg Ulcer on Elderly Diabetic

Presentation

- A 96 year old diabetic female suffering from a venous leg ulcer
- Unresponsive after two months treatment with a dry dressing

Treatment for 4 weeks with Manuka Health Wound Dressings

- 95% healed with good granulation tissue in remaining wound bed
- Low moisture, infection free, healthy, defined edges

Week 1



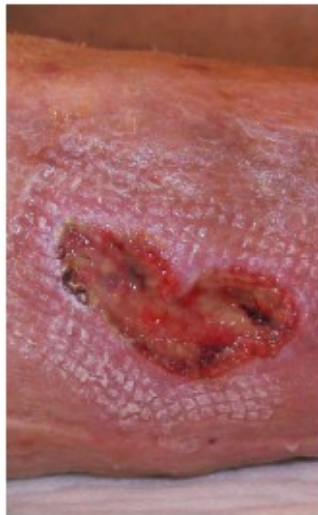

Week 2



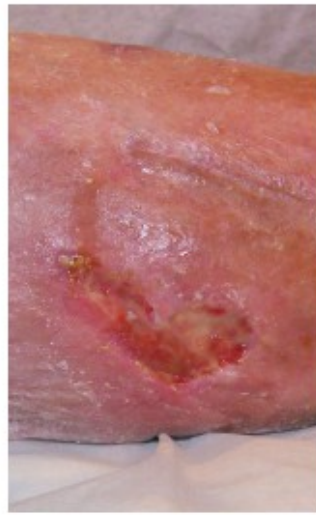

Week 3



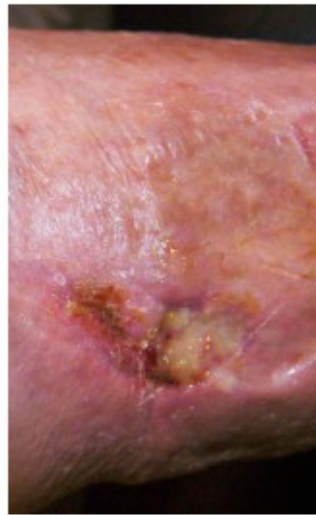

Week 4

